

CORRELATION OF PANORAMIC RADIOGRAPHIC FINDINGS AND CLINICAL FINDINGS OF DENTAL PATIENTS AT MOI TEACHING AND REFERRAL HOSPITAL, KENYA

ABDULLATIF MUHAJI BADRU, PROF G. D. ONDITI ELIAS AND DR. KENNETH. A. OKEMWA



Journal of Health, Medicine and Nursing ISSN 2520-4025 (Online) Vol.7, Issue 4. No.3, pp 28-44, 2022



www.iprjb.org

CORRELATION OF PANORAMIC RADIOGRAPHIC FINDINGS AND CLINICAL FINDINGS OF DENTAL PATIENTS AT MOI TEACHING AND REFERRAL HOSPITAL, KENYA

Abdullatif Muhaji Badru Department of Radiology and Imaging, Moi University

Prof G. D. Onditi Elias Associate Professor: Department of Radiology and Imaging, Moi University

Dr. Kenneth. A. Okemwa Senior Lecturer: Department of Community, Preventive Dentistry and Periodontology, Moi University

Abstract

Purpose: The purpose of this study was to determine the correlation of panoramic radiographic findings and clinical findings among dental patients at Moi Teaching and Referral Hospital (MTRH), Kenya.

Materials and Methods: This was a hospital based cross sectional study conducted at the Radiology and Imaging department and dental department at Moi Teaching and Referral Hospital from September, 2019 to June, 2020. A total of 93 consenting patients were enrolled using systematic random sampling. Standard chart review forms were administered, and clinical examination findings documented. Panoramic radiograph findings were then discussed with a consultant radiologists and findings recorded. Descriptive statistics were carried out. Categorical variables were summarized as frequencies and proportions, and reported in tables. Numerical variables were summarized as median and interquartile ranges. Cross tabulation was done to compare clinical examination and panoramic radiograph findings where total raw agreement was reported as proportions.

Results: 93 patients whose ages ranged from 5-73 years with a mean of 29 years were included into the study. Radiographic features of dental caries were present in 54% of panoramic radiographs compared to clinical examination (50.5%) while 23.7% of radiographs revealed impacted teeth compared to clinical examination (19.4%). Radiographic features of periodontitis were observed in 14% compared to clinical examination (16.1%). Fractures (12.9%) were observed radiographically compared to (10.7%) clinically. Periapical lesions (8.6%) were observed radiographically compared to clinical examination (6.4%). Temporo-mandibular disorder (6.5%) were observed both on radiographs and clinical examination. Radiographic features of missing teeth (3.2%) were observed compared to clinical examination (1.1%) while only 1.1% of malpositioned teeth were observed radiographically compared to clinical examination (2.2%). Notably, mandibular lesions (3.2%) and nasal congestion (14%) were only discovered radiographically. The overall raw agreement between panoramic radiograph and clinical examination was 75.3% (70/93) with a p value of less than 0.001.

Unique contribution to theory, practice and policy: The study recommends that all patients presenting with dental conditions should be done panoramic radiograph to improve diagnosis. Moi Teaching and Referral Hospital and the Ministry of Health to consider routine panoramic radiographs in the guidelines for the assessment of dental patients in all the hospitals offering, dental health services

Key words: Panoramic Radiographic, Clinical Findings, Dental Patients, Moi Teaching and Referral Hospital (MTRH)

Journal of Health, Medicine and Nursing ISSN 2520-4025 (Online) Vol.7, Issue 4. No.3, pp 28-44, 2022



www.iprjb.org

INTRODUCTION

Oral health is an integral part of the general health of the human body. It contributes to the overall health and quality of life. The World Health Organization (WHO) defines oral health as "a state of being free from chronic mouth and facial pain, oral and throat cancer, oral infection and sores, periodontal (gum) disease, tooth decay, tooth loss, and other diseases and disorders that limit an individual's capacity in biting, chewing, smiling, speaking, and psychosocial well-being." Poor oral hygiene can lead to various dental conditions, and has well been linked to heart disease, cancer, and diabetes (Choi, 2011).

Panoramic radiography is a simplified extra-oral procedure which visualizes the entire maxillamandibular region on a single film. Panoramic radiography has become a popular and valuable diagnostic tool in dentistry. Panoramic radiography has been used for routine screening of dental patients because it allows examination of the entire dentition, alveolar bone, temporomandibular joints, and adjacent structures easily (Choi, 2011).

Panoramic radiography has become a common imaging modality in dental practice. It has proven to be a valuable imaging tool in the dentist's armamentarium. However, the panoramic radiograph produces a complex projection of both the mandible and maxilla with multiple superimpositions which may be exacerbated by technical errors in image acquisition. Furthermore, the panoramic projection shows many anatomic structures outside of the jaws that can result in additional challenges during interpretation (Perschbacher, 2012). Effective interpretation of panoramic radiographs starts with understanding the normal anatomy of the head and neck and how the structures appear in this type of the image. Some of the examples of challenges experienced during interpretations include variations of anatomy and radiological artefacts (Choi, 2011). However, to justify routine use of OPG, it would be necessary to demonstrate a significant diagnostic yield that outweighed the risks of radiation exposure (Rushton, Horner & Worthington, 2001).

According to Han, Sheng, Li & Ma (2013) panoramic radiography is one of the most common dental imaging modality for oral examination. However, a minimal increase in the frequency of exposure of diagnostic x-rays is of considerable public health importance (Toossi, Akbari & Rosdi, 2012). A report by Panorama Dental (2021) reported that dental radiology is safe for pregnant women protected by a lead apron. However, Radfar et al (2003) argued against routine panoramic radiography since full mouth periapical x-rays was found to be more effective for complete oral examination. The American Academy of Pediatric Dentistry (2016) recommended a bi-annual full mouth x-ray examination for high risk patients and an annual examination for pediatric patients with a low risk for tooth decay. The report concluded that panoramic radiography with a lead body shield is safe for use in pediatric patients

According to World Health Organization, dental conditions are the most common non-communicable diseases (NCDs) affecting people throughout their lifetime, with dental caries (tooth decay) in permanent teeth being the most prevalent condition assessed (WHO, 2018). Res (2015) also reported an increase in the number of people with untreated oral conditions from 2.5 billion in 1990 to 3.5 billion in 2015, despite improvements in imaging modalities for dental

Journal of Health, Medicine and Nursing ISSN 2520-4025 (Online) Vol.7, Issue 4. No.3, pp 28-44, 2022



www.iprjb.org

conditions. Untreated caries can progress to infection of tooth pulp, which can spread to supporting tissues and the jaws leading to a painful advanced disease (Peterson et al, 2001).

Medical examinations have shown marked improvements in recent years. However, dental examination methods have stagnated due to lack of proper equipment and limited time for thorough examination (Jung, 2009). This means that a lot of patients may be missing out on the benefits of enhanced diagnosis provided by panoramic radiography.

MTRH is a level six referral hospital in Kenya. It has a well-equipped radiology department with a digital OPG machine. However, panoramic radiography is highly underutilized at MTRH with an average of 200 (out of 821) patients referred for panoramic imaging per month (MTRH, 2018). While generally routine use of OPG is recommended in the developed countries, this does not seem to be the case in Kenya. Literature search did not reveal any studies that have been done in Kenya on this issue at the time of this study. Moreover, there is no policy requirement for routine use of OPG in Kenya.

It therefore becomes necessary to have studies that evaluate the benefits of panoramic radiography in diagnosing dental conditions in the Kenyan situation. This will inform policy and dental practice in the country. This study was therefore done to determine the correlation of panoramic radiographic findings and clinical findings among dental patients at Moi Teaching and Referral Hospital, Kenya

METHODOLOGY

This was a hospital based cross sectional study conducted at the Radiology and Imaging department and dental department at Moi Teaching and Referral Hospital from September, 2019 to June, 2020. A total of 93 consenting patients were enrolled using systematic random sampling. Standard chart review forms were administered, and clinical examination findings documented. Panoramic radiograph findings were then discussed with a consultant radiologists and findings recorded. Descriptive statistics were carried out. Categorical variables were summarized as frequencies and proportions, and reported in tables. Numerical variables were summarized as median and interquartile ranges. Cross tabulation was done to compare clinical examination and panoramic radiograph findings where total raw agreement was reported as proportions.

RESULTS

The results are based on 93 patients with dental health condition seen at MTRH and referred for a panoramic radiograph at the radiology and imaging department between September, 2019 and June, 2020. The age of the study participants ranged from 5 to 73 years with a median age of 27.5 (IQR 13.5, 41.5). The peak age was 10-19 years followed by 30-39 years. Table 1 present the socio-demographic characteristics of the participants

Table1: Socio-Demographic Characteristics

	Overall (N=93)	
Age (years)		
N-Miss	1	
Median (IQR)	27.5 (13.5, 41.5)	
Range	5 – 73	
Age Group		
0 - 9	13 (14.13%)	
10 - 19	23 (25%)	
20 - 29	14 (15.2%)	
30 - 39	16 (17.4%)	
40 - 49	12 (13%)	
50 – 59	8 (8.7%)	
60+	6 (6.5%)	
Gender		
Male	47 (50.5%)	
Female	46 (49.5%)	
Occupation		
N-Miss	3	
Employed	10 (11.1%)	
Business	19 (21.1%)	
Farmer/Unemployed/Retired	25 (27.8%)	
Student	36 (40.0%)	
Education level		
N-Miss	2	
Nursery	8 (8.8%)	
Primary	31 (34.1%)	
Secondary	35 (38.5%)	
Tertiary	17 (18.7%)	

Participants were equally distributed in number between gender categories. Most (40%) of the patients were students followed by farmers (27.8%), and about 43% had nursery and primary level of education.

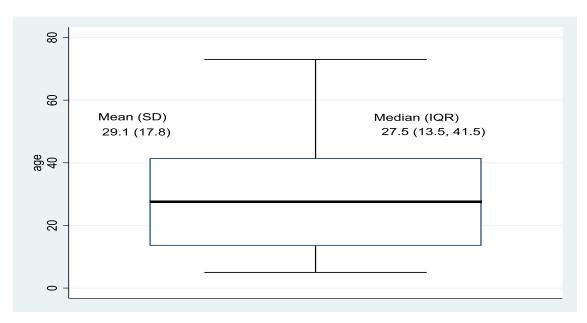

Figure 1: Age distribution

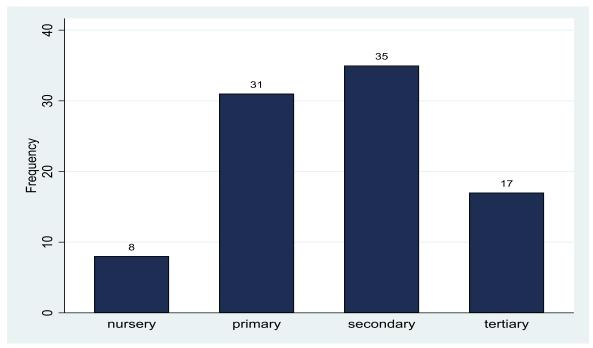

Figure 2: Education level

Table 2: Presenting complaints

	Overall (N=93)
Presenting complaints	
Pain	79 (52.0%)
Swelling	34 (22.0%)
Bleeding gums	21 (14.0%)
Loose teeth	16 (10.0%)
Missing teeth	1 (1.0%)
Mal-positioned tooth	1 (1.0%)

Most of the participants presented with Pain (52.0%) followed by swelling (22.0%) and bleeding gums (14.0%). Only 10% of the participants presented with loose teeth (17.2%). Missing teeth and mal-positioned tooth was in 2.0% of the participants.

Table 3: Panoramic radiograph findings

	Overall (N=93)	
Panoramic radiograph findings		
Dental Caries	51 (54.8%)	
Tooth Impaction	22 (23.7%)	
Periodontitis	13 (14.0%)	
Fracture	12 (12.9%)	
Peri-apical pathology	8 (8.6%)	
TMJ disorders	6 (6.5%)	
Mandibular cyst/lesion	3 (3.2%)	
Missing teeth	3 (3.2%)	
Mal-positioned tooth	1 (1.1%)	
Soft tissues mass	0 (0%)	
Nasal congestion	13 (14.0%)	

As per the panoramic radiograph, half (54.8%) of the patients had dental caries, 23.7% had tooth impaction while nasal congestion and periodontitis were diagnosed in 14% each.

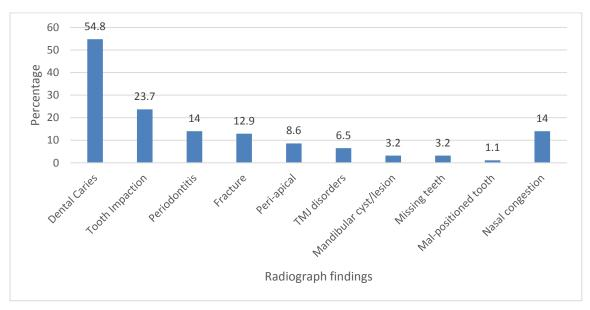

Figure 3: Panoramic radiograph findings

Table 4: Clinical examination findings

	Overall (N=93)
Clinical diagnosis	
Dental caries	47 (50.5%)
Tooth impaction	18 (19.4%)
Periodontitis	15 (16.1%)
Fractures	10 (10.7%)
Periapical lesions	6 (6.4%)
TMJ disorders	6 (6.5%)
Mal-positioned tooth/Displaced teeth	2 (2.2%)
Missing tooth	1 (1.1%)
Soft tissue mass	1 (1.1%)

Clinically, dental caries was identified in 50.5% of the patients while tooth impaction, periodontitis and fractures were identified in 19.4%, 16.1% and 10.7% respectively.

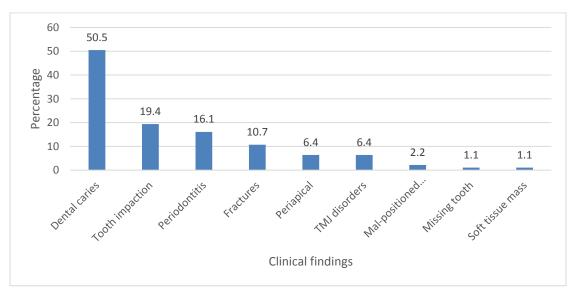

Figure 4: Clinical examination findings

Table 5: Agreement between radiograph and clinical examination findings

	Overall (N=93)
Diagnosis	
Dental Caries	83 (89.3%)
Tooth Impaction	89 (95.7%)
Mandibular cyst/lesion	90 (96.8%)
Periodontitis	91 (97.8%)
Fracture	91 (97.8%)
Periapical pathology	91 (97.8%)
TMJ disorders	91 (97.8%)
Missing teeth	91 (97.8%)
Soft tissue mass	92 (98.9%)
Mal-positioned tooth	92 (98.9%)

Dental caries had a total raw agreement of 89.3% while tooth impaction and mandibular lesion had 95.7% and 96.8% respectively. The overall raw total agreement between clinical examination and radiograph findings was 75.3% (70/93) with a p value of less than 0.001.

Table 6: Summary of agreement between clinical and panoramic findings

Diagnosis	Radiology	Clinical	Agreement	p-value
			Level	
Dental Caries	51	47	83	<0.001c
Tooth Impaction	22	18	89	<0.001f
Periodontitis	13	15	91	<0.001f
Fracture	12	10	91	<0.001f
Peri-apical pathology	8	6	91	<0.001f
TMJ disorders	6	6	91	<0.001f
Missing teeth	3	1	91	<0.001f
Mal-positioned tooth	1	2	92	<0.001f

There was a significant agreement between clinical and panoramic findings in all the diagnosis made with p value less than 0.001.

SAMPLE IMAGES

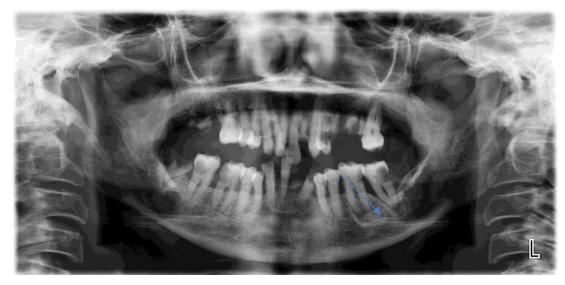

Figure 5: 68 year old with multiple dental caries



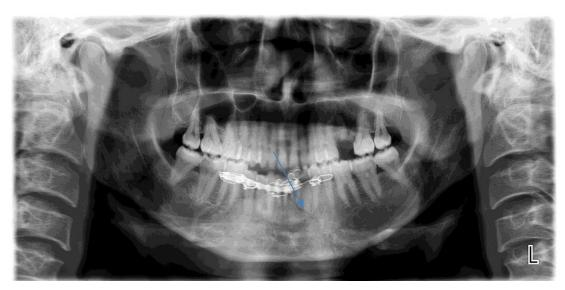

Figure 6: 35 year old with body of the mandible fracture post-operative

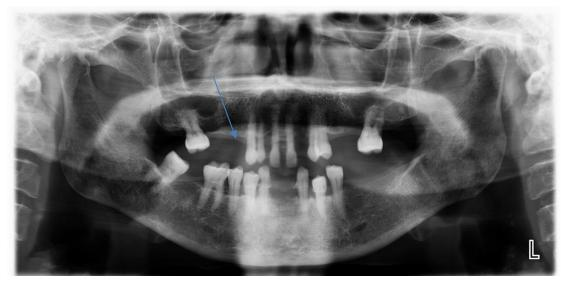

Figure 7: 73 year old with periodontitis and missing teeth

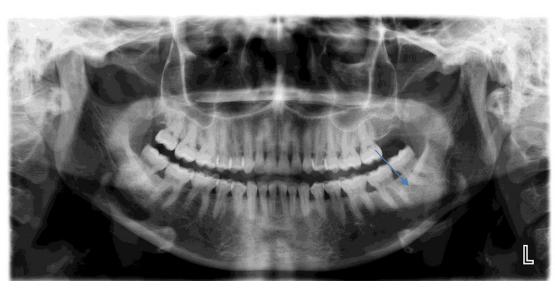

Figure 8: 35 year old with periapical pathology

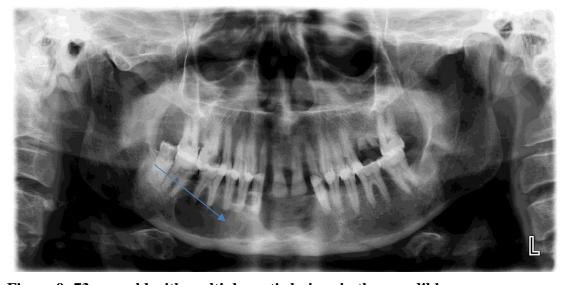

Figure 9: 73 year old with multiple cystic lesions in the mandible

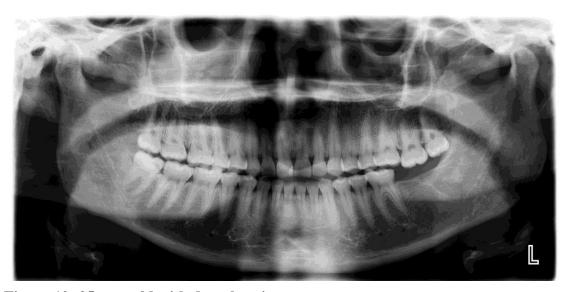

Figure 10: 25 year old with dental caries

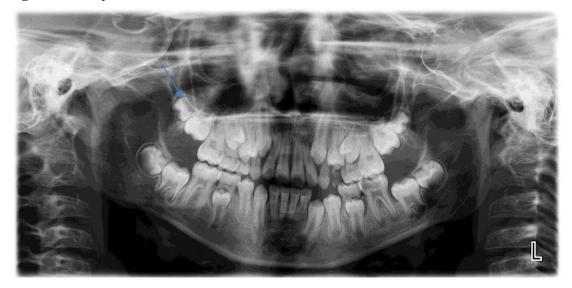

Figure 11: 15 year old with tooth impaction

CONCLUSIONS AND RECOMMENDATIONS

Conclusions

The most common radiographic presentation is dental caries followed by tooth impaction and periodontitis. The most common clinical examination finding is dental caries followed by tooth impaction and periodontitis. The level of agreement between panoramic radiograph findings and clinical examination findings for dental conditions at MTRH was statistically significant. Notably, radiographs did reveal slightly more cases for more of the condition than had been



diagnosed clinically, with the exception of periodontitis. Incidentally, some dental and non-dental conditions were only discovered following radiographic examination

Recommendations

Agreement between Panoramic and Clinical findings in the diagnosis of dental health conditions is substantial, therefore all patients presenting with dental conditions should be done panoramic radiograph to improve diagnosis. Moi Teaching and Referral Hospital and the Ministry of Health to consider routine panoramic radiographs in the guidelines for the assessment of dental patients in all the hospitals offering, dental health services

REFERENCES

- Adams, B. J. (2003). The diversity of adult dental patterns in the United States and the implications for personal identification. *Journal of forensic sciences*, 48(3), 497-503.
- American Dental Association. Survey Center. (1997). The... Survey of Dental Practice: Characteristics of dentists in private practice and their patients. American Dental Association, Survey Center.
- Amrollahi, P., Shah, B., Seifi, A., & Tayebi, L. (2016). Recent advancements in regenerative dentistry: A review. *Materials Science and Engineering: C*, 69, 1383-1390.
- An, S. Y., An, C. H., & Choi, K. S. (2007). Efficacy of panoramic radiography as a screening procedure in dental examination compared with clinical evaluation. *Imaging Science in Dentistry*, *37*(2), 83-86.
- Aumuller, G., Aust, G., Doll, A., Engele, J., Kirsch, J., & Mense, S. (2009). Anatomia. *Rio De Janeiro Rj: Guanabara Koogan*.
- Bhateja, S., Arora, G., &Katote, R. (2015). Evaluation of adult dental patterns on orthopantomograms and its implication for personal identification: A retrospective observational study. *Journal of forensic dental sciences*, 7(1), 14.
- Borisov, N., & Krüger, H. (2021). Formation of the Thebe Extension in the Ring System of Jupiter. *Journal of Geophysical Research: Space Physics*, e2021JA029654.
- Bortoluzzi, M. C., Traebert, J., Lasta, R., Da Rosa, T. N., Capella, D. L., & Presta, A. A. (2012). Tooth loss, chewing ability and quality of life. *Contemporary clinical dentistry*, *3*(4), 393.
- Capurro, D. A., & Davidsen, M. (2017). Socioeconomic inequalities in dental health among middle-aged adults and the role of behavioral and psychosocial factors: evidence from the Spanish National Health Survey. *International journal for equity in health*, 16(1), 34.
- Chenicheri, S., Usha, R., Ramachandran, R., Thomas, V., & Wood, A. (2017). Insight into oral biofilm: primary, secondary and residual caries and phyto-challenged solutions. *The open dentistry journal*, 11, 312.
- Choi, J. W. (2011). Assessment of panoramic radiography as a national oral examination tool: review of the literature. *Imaging science in dentistry*, 41(1), 1-6.

- Civera, V. G., Silla, J. M. A., & Navarro, L. F. (2007). Clinical and radiographic diagnosis of approximal and occlusal dental caries in a low risk population. *Medicina oral, patología oral y cirugía bucal. Ed. inglesa*, 12(3), 16.
- Clark, H. C., & Curzon, M. E. (2004). A prospective comparison between findings from a clinical examination and results of bitewing and panoramic radiographs for dental caries diagnosis in children. *Eur J Paediatr Dent*, 5(4), 203-9.
- Cury, J. A., & Tenuta, L. M. A. (2009). Enamel remineralization: controlling the caries disease or treating early caries lesions?. *Brazilian oral research*, 23, 23-30.
- De Oliveira Capote, T. S., de Almeida Gonçalves, M., Gonçalves, A., &Gonçalves, M. (2015). Panoramic radiography—diagnosis of relevant structures that might compromise oral and general health of the patient. In *Emerging Trends in Oral Health Sciences and Dentistry*. InTech.
- Dental, S. (2014). Prevention and Treatment of Periodontal Diseases in Primary Care Dental Clinical Guidance.
- Dumitrescu, A. L. (2016). Periodontal disease—a Public Health Problem. *Frontiers in public health*, *3*, 278.
- Eigbobo, J. O., & Etim, S. S. (2015). The pattern of dental caries in children in Port Harcourt, Nigeria. *Journal of the West African College of Surgeons*, 5(1), 20.
- Eigbobo, J. O., Nzomiwu, C. L., Etim, S. S., & Amobi, E. O. (2015). The care of traumatic dental injuries in primary schools in Southern Nigeria. *European journal of paediatric dentistry*, 16(3), 197-200.
- El Wazani, B., Dodd, M. N., & Milosevic, A. (2012). The signs and symptoms of tooth wear in a referred group of patients. *British dental journal*, 213(6), E10-E10.
- Farges, J. C., Alliot-Licht, B., Renard, E., Ducret, M., Gaudin, A., Smith, A. J., & Cooper, P. R. (2015). Dental pulp defence and repair mechanisms in dental caries. *Mediators of inflammation*, 2015.
- Ferguson, C. J., & Kilburn, J. (2010). Much ado about nothing: The misestimation and overinterpretation of violent video game effects in Eastern and Western nations: Comment on Anderson et al.(2010).
- Fink, A., Kosecoff, J., Chassin, M., & Brook, R. H. (1984). Consensus methods: characteristics and guidelines for use. *American journal of public health*, 74(9), 979-983.
- Fletcher, P. D., Galal, M. F., & Robinson, B. H. (1985). Structural study of microemulsions of glycerol stabilised by cetyltrimethylammonium bromide dispersed in heptane+chloroform mixtures. *Journal of the Chemical Society, Faraday Transactions 1: Physical Chemistry in Condensed Phases*, 81(9), 2053-2065.
- Gathecha, G., Makokha, A., Wanzala, P., Omolo, J., & Smith, P. (2012). Dental caries and oral health practices among 12 year old children in Nairobi West and Mathira West Districts, Kenya. *Pan African Medical Journal*, 12(1).

- GLOBOCAN (2018). Estimated Cancer Incidence, Mortality and Prevalence Worldwide in 2012. International Agency for Research on Cancer [online] 2012. Available At:http://gco.iarc.fr/today/fact-sheets-populations.
- Goryawala, S. N., Chavda, P., Udhani, S., Pathak, N. V., Pathak, S., &Ojha, R. (2016). A survey on oral hygiene methods practiced by patients attending Dentistry Department at a Tertiary Care Hospital from Central Gujarat. *Journal of International Society of Preventive & Community Dentistry*, 6(2), 115.
- Gupta, N., Gupta, R., Acharya, A. K., Patthi, B., Goud, V., Reddy, Singla, A. (2016). Changing Trends in oral cancer-a global scenario. *Nepal journal of epidemiology*, 6(4), 613.
- Hegde, R., & Awan, K. H. (2018). Effects of periodontal disease on systemic health. *Disease-a-Month*.
- Hopcraft, M. S., & Morgan, M. V. (2005). Comparison of radiographic and clinical diagnosis of approximal and occlusal dental caries in a young adult population. *Community dentistry and oral epidemiology*, 33(3), 212-218.
- Iyer, N. P., Reddy, C. B., Wahidi, M. M., Lewis, S. Z., Diekemper, R. L., Feller-Kopman, D., ... & Balekian, A. A. (2019). Indwelling pleural catheter versus pleurodesis for malignant pleural effusions. A systematic review and meta-analysis. *Annals of the American Thoracic Society*, 16(1), 124-131.
- Jeannotte, L., & Moore, M. J. (2007). The state of aging and health in America 2007.
- Jo, R., Yama, K., Aita, Y., Tsutsumi, K., Ishihara, C., Maruyama, M., ... & Morishima, S. (2021). Comparison of oral microbiome profiles in 18-month-old infants and their parents. *Scientific reports*, 11(1), 1-10.
- Kumar, A., Ghosh, S., &Logani, A. (2014). Occurrence of diversity in dental pattern and their role in identification in Indian population: An orthopantomogram based pilot study. *Journal of forensic dental sciences*, 6(1), 42.
- Kweon, H. H. I., Lee, J. H., Youk, T. M., Lee, B. A., & Kim, Y. T. (2018). Panoramic radiography can be an effective diagnostic tool adjunctive to oral examinations in the national health checkup program. *Journal of periodontal & implant science*, 48(5), 317-325.
- Langland, O. E., Langlais, R. P., & Preece, J. W. (2002). *Principles of dental imaging*. Lippincott Williams & Wilkins.
- Lemeshow, S., Hosmer Jr, W.D., Klar, J., and Lwanga S.K. (1990). Adequacy of sample size in health studies. Chichester. John Wiley & Sons.
- Lira, P. H., Giraldi, G. A., & Neves, L. A. (2009). Panoramic dental X-Ray image segmentation and feature extraction. In *Proceedings of V workshop of computing vision, Sao Paulo, Brazil*.
- Loesche, W. J. (1996). Microbiology of dental decay and periodontal disease. *Medical Microbiology*. 4th edition.

- Loesche, W. J., Giordano, J., Soehren, S., Hutchinson, R., Rau, C. F., Walsh, L., & Schork, M. A. (1996). Nonsurgical treatment of patients with periodontal disease. *Oral Surgery, Oral Medicine, Oral Pathology, Oral Radiology, and Endodontology*, 81(5), 533-543.
- Lyden, P., Buchan, A., Boltze, J., & Fisher, M. (2021). Top Priorities for Cerebroprotective Studies—A Paradigm Shift: Report From STAIR XI. *Stroke*, *52*(9), 3063-3071.
- Maheshwari, B., Varua, M., Ward, J., Packham, R., Chinnasamy, P., Dashora, Y., ... & Rao, P. (2014). The role of transdisciplinary approach and community participation in village scale groundwater management: insights from Gujarat and Rajasthan, India. *Water*, 6(11), 3386-3408.
- Masiga, M.A, & M'Imunya, J.M. (2013). Prevalence of dental caries and its impact on quality of life (QoL) among HIV-infected children in Kenya. The journal of clinical Pediatric Dentistry 38(1), 83
- Masiga, M.A. (2016). Determinants of oral healthcare among female caregivers of children with HIV/AIDS in Nairobi City County, Kenya. University of Niarobi repository [online] 2021. Available At: http://eropistory.uonbi.ac.ke.
- Mira, A., Simon-Soro, A., & Curtis, M. A. (2017). Role of microbial communities in the pathogenesis of periodontal diseases and caries. *Journal of clinical periodontology*, 44, S23-S38.
- Moll et al. (2013). Comparison of clinical and dental panoramic findings: a practice-based crossover study. BMC Oral Health, 13:48.
- Nazir, M. A. (2017). Prevalence of periodontal disease, its association with systemic diseases and prevention. *International journal of health sciences*, 11(2), 72.
- Needleman, I. (2018). Oral Health, the Elite Athlete, and Performance. *Sports Dentistry: Principles and Practice*, 139-157.
- Paris, S., & Meyer-Lueckel, H. (2009). Masking of labial enamel white spot lesions by resin infiltration—a clinical report. *Quintessence international*, 40(9).
- Parisotto, T. M., Steiner-Oliveira, C., Silva, C. M., Rodrigues, L. K., & Nobre-dos-Santos, M. (2010). Early childhood caries and mutans streptococci: a systematic review. *Oral Health Prev Dent*, 8(1), 59-70.
- Peng, J., Zeng, X., Townsend, J., Liu, G., Huang, Y., & Lin, S. (2021). A Machine Learning Approach to Uncovering Hidden Utilization Patterns of Early Childhood Dental Care Among Medicaid-Insured Children. *Frontiers in Public Health*, 8, 1025.
- Perez, I. E. (2015). Dental Patterns in Peruvians: A panoramic Radiography Study. *The Journal of Forensic Odonto-stomatology*, 33(2), 9.
- Perschbacher, S. (2012). Interpretation of panoramic radiographs. Australian dental journal, 57, 40-45.
- Petersen, P. E., & Ogawa, H. (2016). Prevention of dental caries through the use of fluoride—the WHO approach. *Community Dent Health*, *33*(2), 66-68.

- Shahin, K. A., Chatra, L., & Shenai, P. (2013). Dental and craniofacial imaging in forensics. *Journal of Forensic Radiology and Imaging*, 1(2), 56-62.
- Silva, R. F. D., Nunes, F. G., FariaNeto, J. C. D., Rege, I. C. C., &DarugeJúnior, E. (2012). Forensic importance of panoramic radiographs for human identification. *RGO*, 60(4), 531-527.
- Simangwa, L. D. (2020). Oral diseases and problems, and oral impacts on daily performances among adolescents living in Maasai populated areas in Tanzania.
- Singh, S., Bhargava, D., & Deshpande, A. (2013). Dental orthopantomogram biometrics system for human identification. *Journal of forensic and legal medicine*, 20(5), 399-401.
- Taghi, A., & Motamedi, M. H. K. (2009). Riga-Fede disease: a histological study and case report. *Indian Journal of Dental Research*, 20(2), 227.
- Tate, S. S., & Meister, A. (1977). Affinity labeling of gamma-glutamyl transpeptidase and location of the gamma-glutamyl binding site on the light subunit. *Proceedings of the National Academy of Sciences*, 74(3), 931-935.
- Tellez, M., Zini, A., &Estupiñan-Day, S. (2014). Social determinants and oral health: an update. *Current Oral Health Reports*, 1(3), 148-152.
- Thiriar, S., Deroux, E., Dourov, N., Evrard, L., Peny, M. O., Simon, P., & Parent, D. (1998). Granulomatous vulvitis, granulomatous cheilitis: a single diagnosis? *Dermatology*, 196(4), 455-458.
- Yılancı, H. Ö., Akkaya, N., &Göksülük, D. (2017). A preliminary study of dental patterns in panoramic radiography for forensic identification. *Rom J Leg Med*, 25, 75-81.