KHAT USE AND KHAT INDUCED ORAL WHITE LESIONS AMONG KHAT AND TOBACCO USERS AT TWO SITES IN KENYA

Article · December 2015					
CITATIONS	ONS READS				
0	151				
2 authors	hors, including:				
	Ochiba Lukandu				
	Moi University				
	13 PUBLICATIONS 140 CITATIONS				
	SEE PROFILE				
Some of the authors of this publication are also working on these related projects:					
Project	Khat Study View project				
Project	Oral carcinogenic mechanisms View project				

KHAT USE AND KHAT INDUCED ORAL WHITE LE-SIONS AMONG KHAT AND TOBACCO USERS AT TWO SITES IN KENYA

Lukandu M O, Koech S L

Department of Maxillofacial Surgery, Oral Medicine & Pathology and Radiology, School of Dentistry, Moi University, Eldoret, Kenya

Abstract

Background: Long term chewing of khat is associated with white lesions on the oral mucosa some of which depict histopathological changes. However, due to the limited number of studies in this area, the clinical nature of these white lesions has not been clearly defined, especially when khat is used alongside tobacco.

Objective: The purpose of this study was to describe user characteristics and clinical features of lesions induced by chronic chewing of khat on the oral mucosa.

Material and Methods: This was a descriptive cross sectional study carried out among 54 volunteers in Eldoret and Meru towns of Kenya. These consisted of 14 chronic khat chewers, 30 chronic khat chewers who also smoked tobacco and 10 nonchewers. Their oral mucosa was examined for clinical changes and comparisons were made between the three groups in terms of user characteristics and clinical appearance of the lesions.

Results: Fifty seven percent of all khat chewers preferred to chew on the left side compared to 9% who preferred the right side. Whereas all khat chewers presented with lesions on the buccal mucosa, nonchewers did not present with any pathological changes. The lesions extended to involve the tongue in 36% and the gingiva in 25% of the chewers. Most khat chewers (86%) presented with mixed white and brown discoloration with only a few presenting with purely white or brown lesions. Sixty three percent of the chewers presented with smooth and plaque-like lesions and the rest presented with mild wrinkling. Smoking tobacco had limited effect on khat induced oral mucosa lesions.

Conclusions: Results show that chronic khat use is associated with changes on the oral mucosa that manifest mainly as white, brown or mixed white and brown discoloration.

Key Words; - Khat, oral lesions, clinical, buccal mucosa

Introduction

plant contain a chemical known as Meru regions. cathinone which has a psychoactive

In Kenya, the habit is more common in animal studies has shown that khat

Fresh leaves and shoots of the khat North Eastern, coastal, Nairobi and decreases the systemic capacity of the body to handle reactive oxygen species (3). During chewing sessions, large effect comparable to amphetamine. According to previous research, khat amounts of khat leaves, shoots and (5). Therefore, oral tissues, especially Uasin Gishu counties of Kenya. the oral mucosa, are exposed to high doses of khat constituents during khat Methods chewing rendering them susceptible to **Study design and study subjects** its potentially toxic effects.

keratotic white lesions which occur in Based on previous studies (11, 12), a the same region within the vestibule or calculated minimum sample size of 14 buccal mucosa where the khat bolus is participants was required for each placed while chewing (6). Some of study group. The study was approved these oral lesions have been reported to by the regional Institutional Research show histopathological changes like and Ethics Committee (IREC) vious research, the risk for developing to participate in the study was made in these lesions is especially high among Eldoret and Meru towns of Kenya, and khat chewers who also use tobacco those willing to participate were rechewing was found to be a risk factor for screening. A total of 54 participants for developing cellular atypia, in addi- who met the inclusion criteria upon tion to hyperkeratosis and infiltration screening were selected from among a higher incidence of head and neck were male and 37 of them were from nonchewers (9, 10) lesions induced by Eldoret. All participants included in potentially malignant(11,12). Due to of the study and signed consent forms. the relatively small number of studies. The study subjects were divided into on khat and the weaknesses of the three groups; 1) a control group of 10 studies already carried out, there is volunteers who were neither tobacco currently no consensus as to whether smokers nor khat chewers, 2) a study khat chewing is a risk factor for devel-group of 14 volunteers who were opment of oral cancer. There is an in- chronic khat chewers but nonsmokers. creasing prevalence in khat use around and 3) a second study group 30 volunthe world, yet many oral health work- teers who were both chronic khat clinical features of khat induced oral first group was the control group, and conditions. The aim of the present consisted of clinically healthy adult

users per day. Over 90 percent of the istics and the clinical changes induced specific clinics for surgical removal of alkaloid content of khat is extracted by chronic khat use alone and when wisdom teeth. into saliva during chewing and most of used together with tobacco on the oral it is absorbed through the oral mucosa mucosa among volunteers in Meru and

This study was a descriptive cross sectional study where participants were Khat has been associated with oral identified through purposive sampling. acanthosis, hyperkeratosis and mild (approval number 000985), A public dysplasia (6). According to some pre- call by study assistants for volunteers products (7). In another study, khat quested to visit specified dental clinics by chronic inflammatory cells (8). many volunteers who responded to the Even though some studies have found public call. All selected participants cancer in khat chewers compared to Meru while 17 participants were from khat have not been considered to be the study were informed of the purpose ers have limited knowledge on specific chewers and tobacco smokers. The

100-500g of khat is chewed by chronic study was to determine user character- male volunteers who had come to the

Clinical procedures

All those recruited into the two study groups were khat chewers who had used khat for more than 5 years (chronic khat chewers). Patients were first subjected to a short interviewer administered questionnaire designed to collect biographic data and information related to khat use, tobacco use and alcohol drinking. Patients were then subjected to a standard clinical examination of the oral mucosa on a dental chair in adequate lighting using dental mirrors and wooden spatulas. Clinical images (photographs) of the mucosa showing the oral lesions were taken for patients in each study group using a Kodak hand held camera (Kodak Easy-Share M575). The photographs were used in further analysis and digital comparison of mucosal changes on a computer. The color and textural changes on the mucosa were clinically graded in four levels namely normal. mild, moderate and severe.

Statistical analysis and generation of

Comparison of group ages and generation of figures was done using Sigma Plot software version 12.5 (Systat Software, Inc., San Jose, CA, USA). Age sets from the three groups were first subjected to Shapiro-Wilk normality test and then compared using one way analysis of variance (ANOVA). This was followed by multiple comparisons using the Holm-Sidak method to determine the levels of significance between groups. A p-value of less than

(5). Therefore, oral tissues, especially Uasin Gishu counties of Kenya. the oral mucosa, are exposed to high doses of khat constituents during khat Methods chewing rendering them susceptible to Study design and study subjects its potentially toxic effects.

keratotic white lesions which occur in Based on previous studies (11, 12), a the same region within the vestibule or calculated minimum sample size of 14 buccal mucosa where the khat bolus is participants was required for each placed while chewing (6). Some of study group. The study was approved these oral lesions have been reported to by the regional Institutional Research show histopathological changes like and Ethics Committee (IREC) acanthosis, hyperkeratosis and mild (approval number 000985). A public dysplasia (6). According to some pre- call by study assistants for volunteers vious research, the risk for developing to participate in the study was made in these lesions is especially high among Eldoret and Meru towns of Kenya, and khat chewers who also use tobacco those willing to participate were reproducts (7). In another study, khat quested to visit specified dental clinics chewing was found to be a risk factor for screening. A total of 54 participants for developing cellular atypia, in addi- who met the inclusion criteria upon tion to hyperkeratosis and infiltration screening were selected from among by chronic inflammatory cells (8), many volunteers who responded to the Even though some studies have found public call. All selected participants a higher incidence of head and neck were male and 37 of them were from cancer in khat chewers compared to Meru while 17 participants were from nonchewers (9, 10) lesions induced by Eldoret. All participants included in khat have not been considered to be the study were informed of the purpose potentially malignant(11,12). Due to of the study and signed consent forms. the relatively small number of studies. The study subjects were divided into on khat and the weaknesses of the three groups; 1) a control group of 10 studies already carried out, there is volunteers who were neither tobacco currently no consensus as to whether smokers nor khat chewers. 2) a study khat chewing is a risk factor for devel- group of 14 volunteers who were opment of oral cancer. There is an in- chronic khat chewers but nonsmokers, creasing prevalence in khat use around and 3) a second study group 30 volunthe world, yet many oral health work- teers who were both chronic khat ers have limited knowledge on specific chewers and tobacco smokers. The clinical features of khat induced oral first group was the control group, and conditions. The aim of the present consisted of clinically healthy adult

users per day. Over 90 percent of the istics and the clinical changes induced specific clinics for surgical removal of alkaloid content of khat is extracted by chronic khat use alone and when wisdom teeth. into saliva during chewing and most of used together with tobacco on the oral it is absorbed through the oral mucosa mucosa among volunteers in Meru and

This study was a descriptive cross sectional study where participants were Khat has been associated with oral identified through purposive sampling.

100-500g of khat is chewed by chronic study was to determine user character- male volunteers who had come to the

Clinical procedures

All those recruited into the two study groups were khat chewers who had used khat for more than 5 years (chronic khat chewers). Patients were first subjected to a short interviewer administered questionnaire designed to collect biographic data and information related to khat use, tobacco use and alcohol drinking. Patients were then subjected to a standard clinical examination of the oral mucosa on a dental chair in adequate lighting using dental mirrors and wooden spatulas. Clinical images (photographs) of the mucosa showing the oral lesions were taken for patients in each study group using a Kodak hand held camera (Kodak Easy-Share M575). The photographs were used in further analysis and digital comparison of mucosal changes on a computer. The color and textural changes on the mucosa were clinically graded in four levels namely normal, mild, moderate and severe.

Statistical analysis and generation of

Comparison of group ages and generation of figures was done using Sigma Plot software version 12.5 (Systat Software, Inc., San Jose, CA, USA). Age sets from the three groups were first subjected to Shapiro-Wilk normality test and then compared using one way analysis of variance (ANOVA). This was followed by multiple comparisons using the Holm-Sidak method to determine the levels of significance between groups. A p-value of less than 0.05 was considered significant.

Results

iects

(range 21 to 52) while the second groups. study group of 30 volunteers had a mean age of 37.0 (range 23 to 55). Tobacco and alcohol use

teers had a mean age of 31.6 years ioral characteristics between these over 20 cigarettes per day.

ences between the study groups, there had smoked tobacco for less than ten was a statistically significant differ- years and the remainder (63%) had ence in the ages of the control group smoked for less than 10 years. Seven and the second study group composed (23%) of the smokers reported to use Age characteristics of the study sub- of khat chewers who also smoked to- less than 1 cigarette per day, 11 (37%) bacco (n = 0.027). Other than the two of them used between 1 and 10 ciga-The control group of 10 volunteers had habits considered under the study and rettes per day, 6 (20%) of them used a mean age of 25.4 years (range 20 to the said age difference, there were no between 11 and 20 cigarettes per day 37). The first study group of 14 volun- other differences in health or behav- and the rest (20%) of the smokers used

Duration of khat chewing

All those recruited into the two study Sixty percent of all khat chewers were Regular alcohol dinking (of about five groups were khat chewers who had aged above 35 years, 37% were aged beer bottles per week) was noted in used khat for more than 5 years between 25 and 35 years and the rest only one (2.3%) khat chewer, and the (chronic chewers), with 20 (45%) of were below 25 years. Among khat khat chewer was also a smoker. Four them having used khat for between 10 chewers who also smoked tobacco, 7% (29%) of the khat chewers, eight and 15 years and 14 (32%) having were below 25 years of age, 37% were (27%) of the khat chewers who also used khat for more than 15 years between 25 and 35 years and the re- smoked tobacco and two (20%) of the (Table 1). Thirty six (82%) of the khat mainder (54%) were above 35 years, nonchewers reported to take alcohol chewers used khat on a daily basis and Half of the khat chewers who were not occasionally, especially during special 17 (39%) of them spent more than 10 smokers were aged between 25 and 35 functions such as birthdays. The only hours chewing khat every day. The years and the other half were above 35 method of tobacco use reported was amount of khat chewed per day ranged years. In the analysis of age differ- smoking, Eleven (37%) of the smokers from 0.5 kg to 2.5kg with 30 (68%) of

Table

Table 1. Comparison of user characteristics between smokers and non smokers

	Smokers	Non smokers	Total
	N (%)	N (%)	N (%)
Duration of khat use (yrs)			
5 - 9	6 (20)	4 (30)	10 (23)
10 - 15	13 (43)	7 (50)	20 (45)
>16	11 (37)	3 (20)	14 (32)
Duration of khat use per day (hrs)			
≤ 10	20 (67)	7 (50)	27 (61)
>10	10 (33)	7 (50)	17 (39)
Amount of khat use per day (kg)			
> 0.5	5 (17)	0 (0)	5 (11)
0.5 - 0.9	6 (20)	3 (21)	9 (21)
1 - 1.4	14 (46)	8 (58)	22 (50)
>1.5	5 (17)	3 (21)	8 (18)
Frequency of khat use in a week	• •		
Daily	26 (87)	10 (70)	36 (82)
>5 days	4 (13)	4 (30)	8 (18)

fresh leaves of khat every day.

Khat chewing characteristics

Participants recorded variations in their buccal mucosa adjacent to the postekhat chewing characteristics, particu- rior teeth in all (100%) of the khat Color of the lesions (Figure 1).

Figures and figure legend

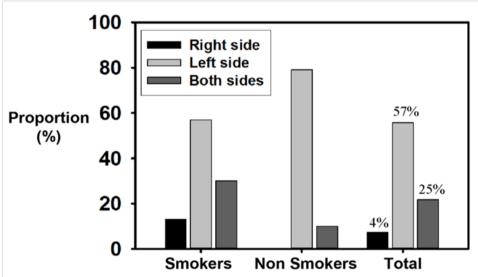

Figure 1. Distribution of khat chewers based on the chewing side.

Site of the lesions

changes affecting more than one part and the palate even though they were lesions that appeared smooth and

Participants who did not chew khat did chewing side. Of the 10 khat chewers duration of khat use as well as increase not show any pathological discolora- who had lesions affecting the palate, 7 in amount of khat used per day. tions on their mucosa. On the contrary, (70%) were tobacco smokers and three khat chewers presented with various (30%) were nonsmokers. Among khat Texture of the lesions forms of oral mucosal color changes in chewers who also smoked tobacco, the The lesions also depicted varying various parts of the mouth. All khat pathological color changes appeared to changes in their texture. Most of the chewers had pathological color extend to other areas of the vestibule khat chewers (63%) presented with

the participants using over 1 kg of of the oral mucosa particularly the buc- consistently more pronounced on the cal mucosa, the tongue, gingiva and buccal mucosa and the adjacent lateral the palatal mucosa. The pathological border of the tongue where the khat color changes were observed on the bolus was placed while chewing khat.

larly their preference to chew khat us- chewers. These buccal lesions were The pathological color changes of the ing only one side of the mouth. Among particularly more pronounced on the oral mucosa in chronic khat chewers all khat chewers. 25 (57%) of them side reported as the chewing side by ranged from mild brown to dark brown preferred to chew on the left side com- the patient (Figure 2). The next most or varying degrees of white discolorapared to only 4 (9%) of them who pre- affected site was the lateral border of tion (Figures 2 and 3). In both chronic ferred to chew on the right side, and 11 the tongue observed in 16 (36%) of the khat chewers and chronic khat chewers (25%) of them who used both sides of chewers, followed by the gingiva who smoked tobacco, either white or the mouth to chew khat. Of the non- around the posterior teeth observed in brown or in most cases mixed white smokers who also chewed khat, 8 11 (25%) of the chewers and the palate and brown discoloration of the mucosa (57%) of them preferred to chew on seen in 10 (23%). On the tongue, the was seen. Other than the localization the left side while only 2 (14%) pre- pathological color changes were local- of the lesions, there appeared to be no ferred to chew on the right side ized on the side of the tongue that con-other differences in type and degree of tacts the khat bolus while chewing khat discoloration among smokers and non (Figure 3) and this coincided with smokers. Only four (9%) of the khat chewers presented with lesions that were classified as purely white lesions. and three of them were khat chewers who also smoked tobacco. Two (5%) of the khat chewers presented with purely brown pigmentation and both of them were nonsmokers. The rest of the khat chewers (86%) presented with mixed white and brown discoloration affecting various sites in the mouth. On further analysis done by grading of discolored lesions, the degree of white discoloration increased with the amount of khat chewed per day rather than the duration of khat chewing (Figure 4). However, the brown disthe side identified by the patient as the coloration increased with increase in

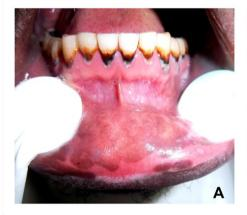

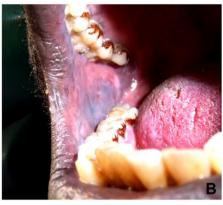

Figure 2. Clinical photographs of the oral mucosa in chronic khat chewers. Panel A shows widespread brown pigmentation affecting the labial mucosa in a non smoker who chewed more than 1 kg of khat per day. Panel B shows mixed brown and white color changes on the buccal mucosa of a man who chewed less than 1 kg of khat per day and also smoked between 10 and 20 cigarettes a day.

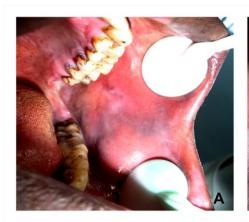

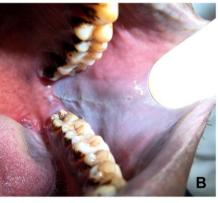

Figure 3. Clinical photographs of the oral mucosa in khat chewers. Panel A shows mild white and brown pigmentation on the buccal mucosa in a man who had used both khat and tobacco. Panel B shows extensive white color changes on the buccal mucosa of a man who chewed more than 2 kg of khat a day and also smoked more than 20 cigarettes. Notice the white lesion affecting the adjacent lateral border of the tongue.



Figure 4. Variation in degree of white and brown discoloration as well as wrinkling with the duration and amount of khat use. The grade shown is the grade assigned to the majority of the participants in the specific group. (Light grey rectangles show mild changes, dark grey rectangles show moderate changes and black rectangles show severe changes)

plaque-like in texture. Twelve (27%) of them presented with lesions that were rough or wrinkled with rugged mucosa that appeared folded in some areas. Five of the non-smokers (36%) presented with wrinkling within the lesions whereas 7 of the smokers (23%) showed wrinkling within the lesions. Also, those using more than 1 kg of khat per day showed more wrinkled texture when compared to those using less than 1kg of khat per day. Severe forms of wrinkling were not noted even among heavy khat chewers, but the wrinkling was noted to be more pronounced among those using larger amounts of khat per day rather than the duration of khat use. These textural parameters were however not subjected to further analysis to determine the exact association because of the small sample sizes in each group.

Discussion

Khat use is widespread in certain parts of Kenya such as the Meru, coastal and Nairobi regions. In the present study, we sought to compare user characteristics and clinical changes seen on the oral mucosa of volunteers who were chronic khat chewers and chronic khat chewers who also smoked tobacco. Chronicity in khat chewing especially in relation to induction of oral white lesions has previously been defined as period of use exceeding 2 years as well as high frequency and not necessarily the amount of khat consumed per sitting (6, 7, 12). We therefore focused on chewers who had used khat for over 5 years. The typical chronic khat chewer in this study was an adult male aged above 30 years who often abused tobacco as well.

African Journal of **Oral Health Sciences**

This study demonstrated that khat in- the observations in all these studies are to khat use has also been described in a the tongue especially on the side of the to our findings, a study by Ali et al who were heavy smokers. mouth most often used for chewing found that the risk for developing oral khat. The study also demonstrated that white lesions is especially high among A recent systematic review ranked oral the left side of the mouth was the most khat chewers who also use tobacco mucosal white lesions as the most preferred side used for chewing khat. products (7). More studies with larger prominent of all oral conditions associ-These results are comparable to those samples sizes are needed to provide a ated with chronic abuse of khat (17). In found in a number of previous studies clearer picture on this issue. where khat induced white lesions were mainly seen on the buccal and gingival With regard to color of the lesions, regard to the clinical nature of oral mu-14).

tion of the oral lesions (6). However, cosa (15). Brown pigmentation related

mucosa and were more pronounced on only a small proportion of khat chew- cosal lesions associated with long term the left side of the mouth which was ers (less than 10%) presented with le- use of khat. In addition, the study demost often the chewing side (12, 13, sions that could be classified as purely scribes user characteristics such as duwhite or brown lesions. Most of the ration of khat chewing, amount of khat khat chewers presented with lesions chewed and other factors that could Use of tobacco alongside khat chewing that showed a mixed white and brown influence the various clinical presentawas found to be a common practice, discoloration. In both chronic khat tions of the oral lesions induced by and all participants who used tobacco chewers and chronic khat chewers who khat chewing. did so by smoking. Tobacco smoking smoked tobacco, either white or brown was noted particularly in chronic khat or in most cases mixed white and Conclusion chewers aged more than 35 years, and brown discoloration of the mucosa was The findings of this study identify mumost of these smokers used between 1 seen. The degree of whitening in-cosal white and brown discoloration as and 10 cigarettes per day. In general, creased with increase in amount of key clinical features of chronic khat the clinical appearance of mucosal le- khat chewed per day. Brown discolora- chewing. From the findings here, it sions was found to be similar in khat tion increased with both amount of appears that concomitant smoking of chewers who smoked tobacco and khat chewed per day and duration of tobacco has limited effect on the clinithose who did not smoke tobacco. This khat use in years. In this study, most of cal appearance of khat induced oral agrees with findings in a recent study the oral lesions appeared smooth par- mucosal lesions. among chronic khat chewers in Yemen ticularly among khat chewers who which found that water-pipe smoking were also smokers. However, mild Study limitations and cigarette smoking did not cause wrinkling in texture was observed in significant change in clinical presenta- about a third of the khat chewers. tion of oral lesions in the chronic khat These findings are similar to those in a chewers (14). In yet another study, previous study which found that mucoeven though tobacco use was found to sal lesions resulting from khat use vary correlate with presence of oral lesions in relation to the duration of khat in khat chewers, the lesions were chewing. The lesions included whitenclearly well localized in the sites used ing, whitening with mild corrugation, for khat chewing, indicating that khat frictional keratosis and frictional kerause was the major factor in the inductosis with mild corrugation of the mu-

duced oral lesions are often well local- contrary to the expectation that con- separate study (16) in which the pigized in areas of the mouth that contact comitant tobacco use would essentially mentation was found to be independent the khat bolus while chewing. These worsen the clinical appearance of khat of pigmentation associated with toare found on the buccal mucosa and induced white lesions. Indeed, contrary bacco use even among khat chewers

> spite of its limitations, this study does bring out additional information with

One key limitation of the study was the small sample sizes particularly in the control group, occasioned by failure to get adequate numbers of volunteers. Inclusion of a fourth group of participants consisting of tobacco smokers who do not chew khat could also have provided additional information. Most of the comparisons between groups were not subjected to statistical tests because of low sample sizes and use of non numerical measures. Larger studies

with adequate sample sizes are recom- and norephedrine after the chewing of mended to confirm the findings in this khat leaves. British journal of clinical study.

Acknowledgement

We thank the staff at the Moi University School of Dentistry and Meru District Hospital for their assistance in clinical procedures.

Funding

This study was funded by Moi University through the Graduate Studies Research and Extension Committee.

References

- 1. Al-Habori M. The potential adverse effects of habitual use of Catha edulis (khat). Expert opinion on drug safety. 2005;4(6):1145-54.
- 2. Kassie F, Darroudi F, Kundi M, Schulte-Hermann R, Knasmuller S. Khat (Catha edulis) consumption causes genotoxic effects in humans. International journal of cancer Journal international du cancer. 2001;92 (3):329-32.
- 3. Al-Oirim TM, Shahwan M, Zaidi KR, Uddin Q, Banu N. Effect of khat, its constituents and restraint stress on free radical metabolism of rats. Journal of ethnopharmacology. 2002;83(3):245 -50.
- 4. Sawair FA, Al-Mutwakel A, Al-Eryani K, Al-Surhy A, Maruyama S, Cheng J, et al. High relative frequency of oral squamous cell carcinoma in Yemen: qat and tobacco chewing as its aetiological background. International journal of environmental health research. 2007;17(3):185-95.
- 5. Toennes SW, Harder S, Schramm M, Niess C, Kauert GF. Pharmacokinetics of cathinone, cathine

- pharmacology. 2003;56(1):125-30.
- 6. Ali AA, Al-Sharabi AK, Aguirre JM, Nahas R. A study of 342 oral keratotic white lesions induced by qat chewing among 2500 Yemeni. Journal of oral pathology & medicine: official publication of the International Association of Oral Pathologists and the American Academy of Oral Pathology. 2004;33(6):368-72.
- 7. Ali AA. Histopathologic changes in oral mucosa of Yemenis addicted to water-pipe and cigarette smoking in addition to takhzeen al-qat. Oral surgery, oral medicine, oral pathology, oral radiology, and endodontics. 2007;103(3):e55-9.
- 8. Ahmed HG, Omer AS, Abd Algaffar SA. Cytological study of exfoliative buccal mucosal cells of Qat chewers in Yemen. Diagnostic cytopathology. 2011;39(11):796-800.
- 9. Soufi HE, Kameswaran M, Malatani T. Khat and oral cancer. The Journal of laryngology and otology. 1991;105 (8):643-5.
- 10. Nasr AH, Khatri ML. Head and neck squamous cell carcinoma in Hajjah, Yemen. Saudi medical journal. 2000;21(6):565-8.
- 11. Ali AA. Histopathologic changes in oral mucosa of Yemenis addicted to water-pipe and cigarette smoking in addition to takhzeen al-qat. Oral surgery, oral medicine, oral pathology, oral radiology, and endodontics. 2007;103:e55-9.
- 12. Ali AA, Al-Sharabi AK, Aguirre JM. Histopathological changes in oral mucosa due to takhzeen al-qat: a study

- of 70 biopsies. Journal of oral pathology & medicine. 2006;35(2):81-5.
- 13. Gorsky M, Epstein JB, Levi H, Yarom N. Oral white lesions associated with chewing khat. Tobacco induced diseases. 2004;2(3):145-50.
- 14. Schmidt-Westhausen AM. Al Sanabani J, Al-Sharabi AK. Prevalence of oral white lesions due to gat chewing among women in Yemen. Oral diseases. 2014;20(7):675-81.
- 15. Halboub E, Dhaifullah E, Abdulhuq M. Khat chewing and smoking effect on oral mucosa: a clinical study. Acta medica (Hradec Kralove) / Universitas Carolina, Facultas Medica Hradec Kralove. 2009;52(4):155-8.
- 16. Yarom N, Epstein J, Levi H, Porat D, Kaufman E, Gorsky M. Oral manifestations of habitual khat chewing: a case-control study. Oral surgery, oral medicine, oral pathology, oral radiology, and endodontics. 2010;109(6):e60-6.
- 17. Astatkie A, Demissie M, Berhane Y. The association of khat (Catha edulis) chewing and orodental health: A systematic review and metaanalysis. South African Medical Journal. 2014;104(11)

Corresponding author Dr. Ochiba M. Lukandu School of Dentistry, Moi University P.O Box 4606-30100 Eldoret, Kenya Email: ochiba.lukandu@gmail.com